Case Reports

Aneurysm of the left Coronary Artery stem

Case report and literature review

THEOFILOS M. KOLETIS, CHRISTOS SEFERLIS, CHRISTOS GALANIS

Department of Cardiology, NIMTS Hospital

Key words: Aneurysm, coronary artery, myocardial infarction. We describe a case of coronary artery aneurysm in a 40-year-old male patient. The patient presented with an anterior myocardial infarction, treated promptly with thrombolytic therapy. Coronary angiography revealed a prominent aneurysm of the left main coronary artery, without significant stenoses in the coronary arteries. This is a rare finding, which is best treated with a combination of anticoagulant and antiplatelet therapy. If such therapy fails, then surgical repair or implantation of a graft-stent is advocated.

Manuscript received: January 9, 2001; Accepted: November 21, 2001

Correspondence: Theofilos Koletis

59, Ipsilantou st.
115 21 Athens
e-mail:
thkolet@cc.uoi.gr

oronary artery aneurysms are a relatively rare finding^{1,2}. In Far East populations, the main cause of coronary artery aneurysms is Kawasaki syndrome³. On the contrary, in the western world, coronary artery atherosclerotic disease constitutes the main cause of this syndrome⁴. In their majority, such aneurysms affect the anterior descending or the right coronary artery^{4,5}. This article describes a patient with an aneurysm of the left main coronary artery stem, without significant stenoses in the coronary arteries.

Case description

A male patient, 40 years old, without previous history, presented with prolonged precordial pain following moderate exercise. He was transferred to another hospital, where acute anterior myocardial infarction was diagnosed and was treated with classic (aspirin, b-blockers, nitrates, heparin) and fibrinolytic treatment. His recovery was uncomplicated and he left the Intensive Care Unit 48 hours later. He was

released from the hospital 7 days later and the following treatment was prescribed: b-blocker, angiotensin converting enzyme inhibitor (ACE-inhibitor) and aspirin. The patient was a smoker (20 packs X years), presented dyslipidemia and had a positive family history of coronary disease.

After his release from the hospital, the patient had multiple chest pain episodes, without any clear angina characteristics. However, due to his young age, he was referred to a tertiary Health Centre. He was hospitalized as planned, 19 days following the myocardial infarction and underwent to coronary angiography. Significant aneurysm distention of the main stem of the left coronary artery was observed with a non-significant stenosis (20%) in the origin of the anterior descending, without any other stenoses of the coronary arteries (Figures 1 and 2). Left ventriculography showed hypo-motility of the anterior-apical part with a total ejection fraction of 50%. Blood coagulation examination was conducted, which showed no significant pathological findings, with the exception of increased fibrinogen levels (patient's levels 507.5 mg/dl, with normal values of 180 to 350 mg/dl).

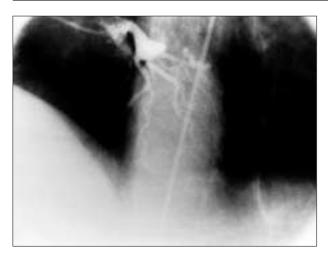

Figure 1. Left anterior oblique view (with cranial angulation) of an aneurysm involving the main stem of the left coronary artery.

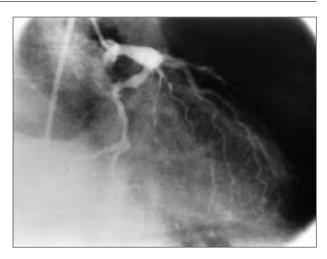

Figure 2. Right anterior oblique view of an aneurysm involving the main stem of the left coronary artery.

A course of conservative treatment was decided upon and it was recommended that the patient follow a pharmaceutical treatment consisting of b-blocker, ACE-inhibitor, aspirin as well as anti-coagulant treatment with acenocoumarol. After a two month follow-up, the patient remained asymptomatic. He underwent an exercise test according to the Bruce protocol, that lasted 10 minutes and was negative for myocardial ischemia. The echocardiograph did not indicate significant valvular disease. Hypomotility was observed in the anterior-apical part, while the overall ejection fraction of the left ventricle was 50%.

Discussion

Coronary arteries aneurysms constitute a rare entity, reaching a percentage of 0.3 to $2\%^{1,2}$. Aneurysm is defined as an increase of the diameter of the coronary vessel twice the diameter of the adjacent non-affected part of the vessel⁵. 1.5-2.0 fold increase of the diameter of the coronary vessel is defined as ectasia of the coronary vessel⁵. In a study of 3200 coronary angiographies, 22 patients were identified with coronary artery aneurysms $(0.68\%)^6$. Aneurysms were found at the stem (12%), the anterior descending (52%), the right coronary artery (20%) and the circumflex artery $(16\%)^6$.

Coronary artery aneurysms are caused by Kawasaki syndrome³ or coronary artery atherosclerosis^{4,5-8}, while a very rare cause is rheumatoid arthritis⁷ and Osler-Weber-Rendu disease⁹. Coronary artery aneurysms related to coronary heart disease, without significant stenoses, are more rare and correspond to a per-

centage lower than 10% of aneurysms of this etiology. Our patient belongs to this latter group.

Aneurysms are clinically manifested with acute myocardial infarction (as in the specific case report) accounting for 30-50% of cases^{5,7,8}. The rest either cause myocardial ischemia or, more often, constitute an occasional finding in coronary angiography^{5,7}.

Treatment of coronary artery aneurysms is mainly pharmaceutical. Although there is no unanimous approach in literature, this treatment consists of a combination of anticoagulants and anti-platelet agents. As was seen in a series of 25 patients, long-term administration of this combination seems to significantly reduce the possibility of a new myocardial infarction⁷.

If the pharmaceutical treatment fails, then a surgical approach is proposed or an intra-coronary stent implanted. The surgical approach involves the plastic correction of the coronary vessel aneurysm using part of a vein¹⁰ or of an artery¹¹.

Recently, we published a case treating a coronary artery aneurysm with the use of coronary stent following failure of the pharmaceutical treatment¹² and a similar paper also appeared from Greek authors¹³. It is based on a new type of coronary stent, consisting of a layer of flexible graft material that is covered by two prostheses. The medium term results of this stent are very good^{11,12}, while a successful stem implantation has been recently announced¹⁴.

Acknowledgements

We thank Mr. Nikolaos Sourlas, Cardiologist, for his valuable assistance.

References

- Oliveros RA, Falsetti HL, Carroll RJ, Heinle RA, Ryan GF: Atherosclerotic coronary artery aneurysm. Report of five cases and review of literature. Arch Intern Med 1974; 134: 1072-1076.
- Swaye PS, Fisher LD, Litwin P, Vignola PA, Judkins MP, Kemp HG, et al: Aneurysmal coronary artery disease. Circulation 1983; 67: 134-138.
- Burns JC, Shike H, Gordon JB, Malhotra A, Shoenwetter M, Kawasaki T: Sequelae of Kawasaki disease in adolescents and young adults. J Am Coll Cardiol 1996; 28: 253-257.
- Hartnell GG, Parnell BM, Pridie RB: Coronary artery ectasia. Its prevalence and clinical significance in 4993 patients. Br Heart J 1985; 54: 392-395.
- Kruger D, Stierle U, Herrmann G, Simon R, Sheikhzadeh A: Exercise-induced myocardial ischemia in isolated coronary artery ectasias and aneurysms ("dilated coronopathy").
 J Am Coll Cardiol 1999; 34: 1461-1470.
- Harikrishnan S, Sunder KR, Tharakan JM, Titus T, Bhat A, Sivasankaran S, et al: Saccular coronary aneurysms: angiographic and clinical profile and follow-up of 22 cases. Indian Heart J 2000 Mar-Apr; 52(2): 178-182.
- Wang KY, Ting CT, St John Sutton M, Chen YT: Coronary artery aneurysms: A 25-patient study. Catheter Cardiovasc Interv 1999 Sep; 48(1): 31-38.

- Von Rotz F, Niederhauser U, Straumann E, Kurz D, Bertel O, Turina MI. Myocardial infarction caused by a large coronary artery aneurysm. Ann Thorac Surg 2000 May; 69(5): 1568-1569.
- 9. Tsuiki K, Tamada Y, Yasui S: Coronary artery aneurysm without stenosis in association with Osler-Weber-Rendu disease a case report. Angiology 1991 Jan; 42(1): 55-58.
- Moriyama Y, Hisatomi K, Shimokawa S, Taira A, Arima S: Coronary artery aneurysm repaired with saphenous vein patch plasty. Ann Thorac Surg 1998; 65: 561-562.
- Lepojarvi M, Salmela E, Huikuri H, Karkola P: Repair of an aneurysm of the left main coronary artery. Ann Thorac Surg 1996; 61(4): 1247-1249.
- Kolettis TM, Kyriakides ZS, Kremastinos DT: Treatment of a coronary artery aneurysm with a novel stent. Clin Cardiol 1999; 22: 759-761.
- Antonellis IP, Patsilinakos SP, Pamboukas CA, Kranidis AJ, Prappa E, Filippatos G, et al: Sealing of coronary artery aneurysm by using a new stent graft. Catheter Cardiovasc Interv 1999; 48(1): 96-99.
- Leung AW, Wong P, Wu CW, Tsui PT, Mok NS, Lau ST: Left main coronary artery aneurysm: sealing by stent graft and long-term follow-up. Catheter Cardiovasc Interv 2000; 51(2): 205-209.